MANCHALA RAJAMOGILI 02/11/2022 14:47:36

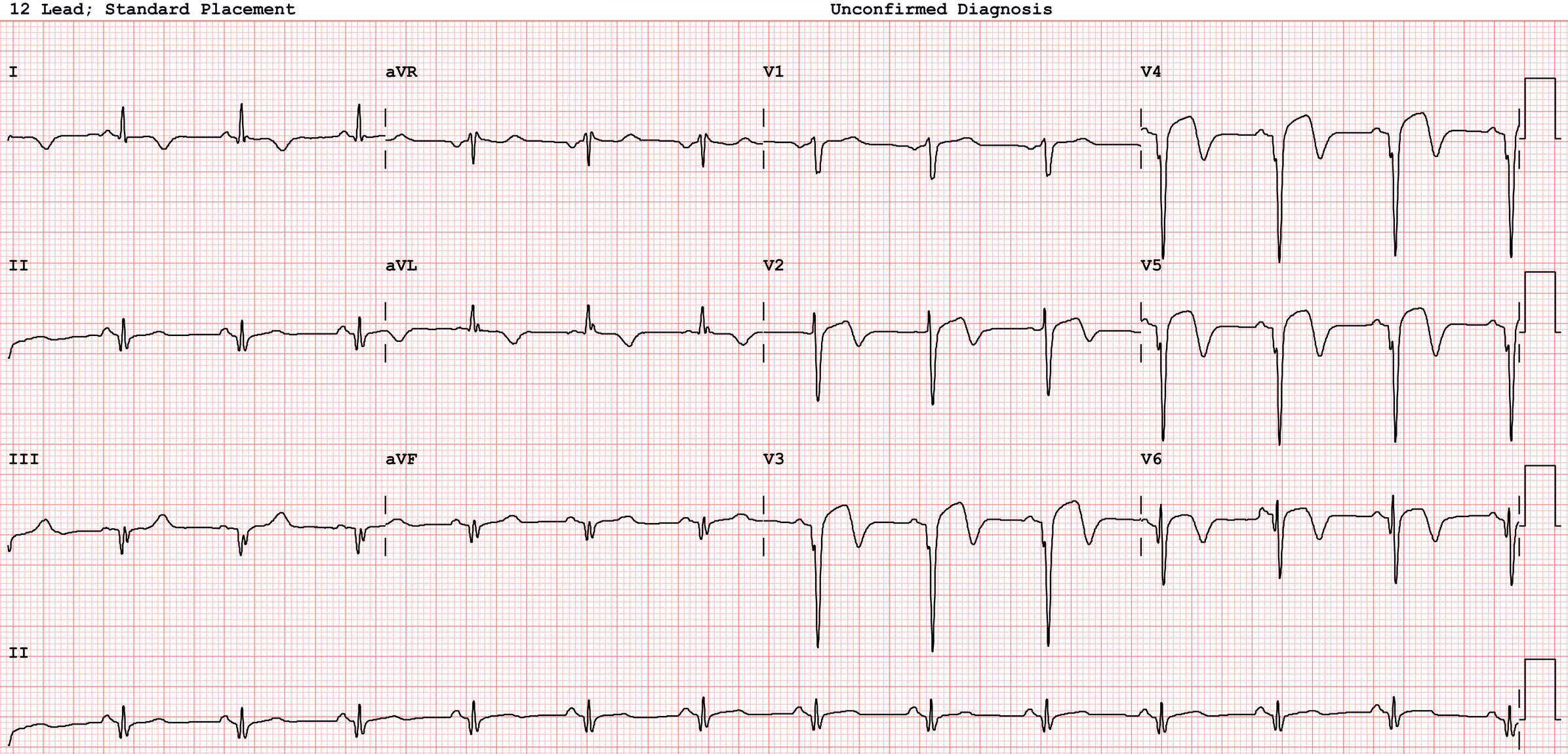
65 Years Male SRINIVASA HEART CENTRE,HNK,WGL.

Rate	79	. SINUS RHYTHM	normal P axis, V-rate 50- 99
RR	759	. BORDERLINE SHORT PR INTERVAL	PR int <120mS
PR	115	. INFERIOR INFARCT, OLD	Q >35mS, II III aVF
QRSD	105	. EXTENSIVE ANTERIOR INFARCT, ACUTE (LAD)	ST >0.20mV, V1-V6
QT	397		
QTcB	456		
QTcF	435		
--AXIS--			
P	49		
QRS	-56		
T	133		

- ABNORMAL ECG -

>>> Acute MI <<<

12 Lead; Standard Placement Unconfirmed Diagnosis



Device: Speed: 25 mm/sec Limb: 10 mm/mV Chest: 10.0 mm/mV F 60~ 0.15-150 Hz 100B CL P?